

A Prospective Study of Reconstructive Procedures for Post Burn Hand Contractures

Nasr Hamid Ahmed Al-Qadasi¹

¹Department of Plastic Surgery and Burns, College of Medicine and Medical Sciences, Sana'a University, Yemen

**Corresponding Author's E-mail: dr.nasr.hamid@gmail.com*

Abstract:

The hand is among the most frequent sites of burns contracture deformity. It represents a common problem and a difficult challenge for many reconstructive surgeons. It is important to restore length, function, and provide good quality skin cover. Our aim is to evaluate the different surgical procedures for resurfacing after release of post burn hand contractures in terms of functional recovery and aesthetic outcome. Totally 30 cases of post burn hand contractures were reconstructed between May 2018 and November 2019 according to site and type of contracture with individualization for each case. All cases were followed up with physiotherapy and splinting devices, functional and aesthetic outcome for each procedure. Results were analyzed as per successful reconstruction, type of procedure, complications, functional and aesthetic outcome. Most of the cases can be resurfaced with skin grafting and few cases have clear indication for flap coverage which needs to be planned and executed cautiously. Z- plasties with proper planning gives maximum length gain with no donor morbidity as other procedures and acceptable appearance. Postoperative physiotherapy and splinting are a must for better outcome in all cases.

Key words: Burns, Contracture, Graft, Flap Hand, Finger, Reconstruction, Physiotherapy, Web space.

Introduction

The hand is the main interface between man and his environment. It is an organ of perception and expression (1). Unfortunately; it is also the most vulnerable part of the body to be affected by burn injuries (2). These injuries are unique and therefore categorized as major injuries by the American Burn Association, a categorization that emphasizes the importance of the hand not only to the burned individual but also to society as a whole (3).

Severely functionally limiting complications can follow deep thermal injury to the hand (4). Post burn hand deformities, unlike others have a wide variety of presentations. The combinations of deformities can have bizarre presentations, especially when there is a flexion contracture of one joint and an extension contracture of the adjacent joint(5).

Children, particularly infants rolling into unprotected fires or exposed to hot liquids, home electrical current and explosions of poorly made stoves, are the most common causes of burns in this age at our society. For adults especially females, burns in the kitchen due to leak of gas from gas bottles or explosion of gas bottles, exposure to chemicals as in cleaners as well as electrical burns particularly in males, are common causes. Management of post-burn hand deformities can be lengthy and complicated procedure (6).

The mainstays of management of these contractures include complete surgical of scar tissue and resurfacing of the resultant soft tissue defect most commonly with split or full thickness skin grafts. If scar contracture release results in major exposure of the tendons or joints Z- plasties, local flaps, regional flaps, island flaps and distant tissue transfer may be required. Appropriate choice of procedures and timing of surgery followed by supervised early physiotherapy and rehabilitative modalities are essential to prevent initial contracture formation and recontracture after surgical release (6).

The focus of the present study was to evaluate the different surgical procedures for reconstruction of post burn contractures of the hand in terms of functional and aesthetic outcome.

Patients and methods

The present study included patients with post-burn hand contractures that were conducted over the period from May 2018 to November 2019. A total of 30 patients with post-burn hand contractures and of age range between eight months and 50 years with a mean age of 21.5 yr. The patients were 19 females and 11 males. All patients were assessed clinically for site and type of contracture, range of motion and classified according to McCauley (7) into four severity grades table (1), but since Grade I and II were not managed surgically, they were not included in study.

Table 1: McCauley's severity grades

Grade I	Symptomatic tightness but no limitation in range of motion, normal architecture
Grade II	Mild decrease in range of motion without significant impact on activities of daily living, no distortion of normal architecture
Grade III	Functional deficit noted, with early changes in normal architecture of hand
Grade IV	loss of hand function with significant distortion of normal architecture of the hand
Subset classification for grade III and grade IV contracture: A: Flexion contractures B: Extension contractures C: Combination of flexion and extension contractures.	

All patients underwent a variety of surgical procedures, patients with hand contracture with supple skin on both of hand were corrected with Z-plasties. For contractures where Z-plasty or local advancement was not possible, the contracture was released by fish tail incision with or without release of volar plate in inter phalangeal joints, collateral ligaments and / or joint capsulotomy, if the wound bed was good for graft take then split thickness or full thickness skin graft would be done with internal fixation using K-wire. If vital structures (bone, joint, tendon) were exposed after contracture release, loco-regional or distant flaps would be done. K-wires were removed after 3 weeks, sometimes external splints were used if any problem with K-wires.

Physiotherapy started as soon as possible. Scar control measures such as pressure garment, silicon sheet and ointment started after three weeks, once healing of graft / flap were ensured. Patients were followed up weekly for two weeks, two weekly for one month and monthly thereafter. Functional outcome scaled as good if there was improvement more than 75% of normal range for that joint. It was graded poor if improvement less than 50% of normal range. In between these two were graded average recovery. Aesthetic acceptance by the patient was questioned subjectively.

Results

The present study prospectively analyzed 30 patients with post burn contracture of the digits, Web space, and hand who were treated in the center of Burns and Plastic Surgery. Out of 30 patients, 3 cases were operated for contracture of both hands. Table (2) shows classification of burn contractures based on McCauley's severity grade.

Table 2: Classification of burn contractures based on McCauley's severity grade.

McCauley's grade	No. of Hands	Percentage %
Grade III A	14	46.7
Grade III B	3	10
Grade III C	4	13.3
Grade IV A	3	10
Grade IV B	3	10
Grade IV C	3	10
Total	30	100

None of the cases in the study belonged to grade I or grade II. Table (3) shows classification of burn contracture according to the site.

Table 3: Classification of post burn hand contractures according to the site of contracture.

Site of contracture	No. of Cases	Percentage %
Volar surface of index, middle, ring and little fingers	18	60
Volar surface of thumb	3	10
Dorsal surface of thumb	1	3.3
Dorsum of Hand	2	6.7
Palm surface of hand	2	6.7
Volar surface of the wrist	1	3.3
Dorsum surface of the wrist	3	10
Total	30	100

The operative procedure was chosen according to the type and severity of hand contracture, size of the defect after contracture release structures exposed after release of contracture and condition of the surrounding skin. The various reconstructive procedures used for resurfacing after hand contracture release in the study were shown in Table (4).

Table 4: Resurfacing procedures done following contracture release in the study

Surgical procedure	Number of procedures
STSG	7
FTSG	14
Z-plasties	4
Local transposition flap	2
Radial for arm flap	1
Abdominal flap	1
Groin flap	1
Total	30

K wire was used in 23 procedures, external splints in the form of POP slab or thermostatic splints were used following 7 procedures. Functional recovery of joint mobility was assessed for 6 months after surgery. Overall functional improvement in the study was satisfactory with good recovery after 19 (63.4%) resurfacing procedures, average recovery in 7 (23.3%) procedures, and poor recovery in only 4 (13.3%) procedures mainly with STSG procedures. In general, the complications were minimal and the aesthetic results were acceptable to majority of patients.

Case (1)



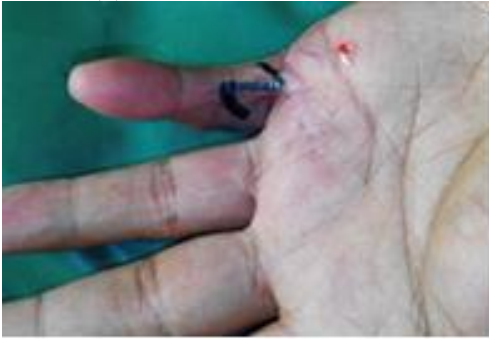

A) Post-burn contracture of left little finger.



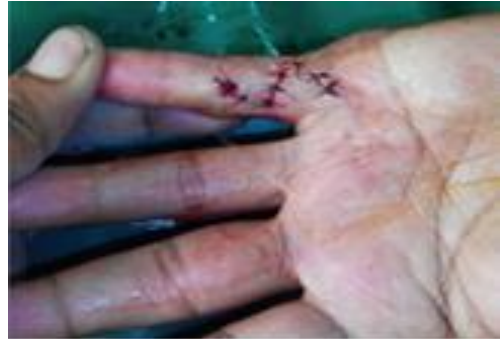

B) Released with two flap Z-plasty.

Case (2)



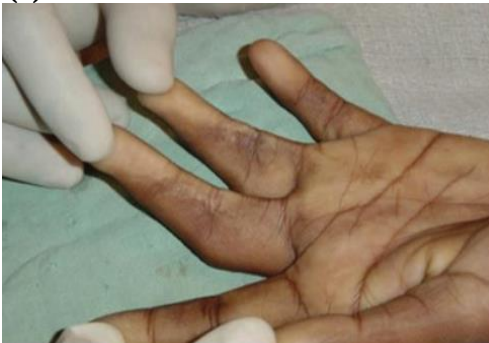

A- Post-burn contracture of left middle and ring fingers.



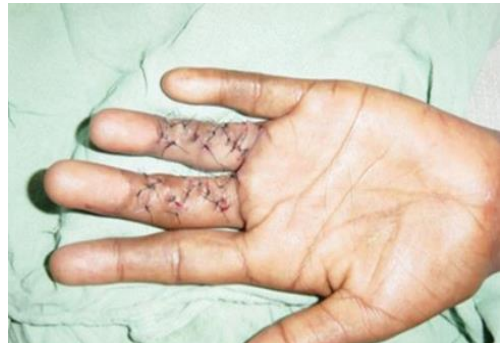

B) Released with four flap Z-plasty.

Case (3):



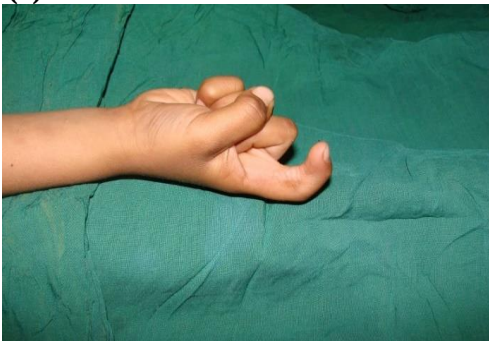

A) post-burn contracture of Rt index volar



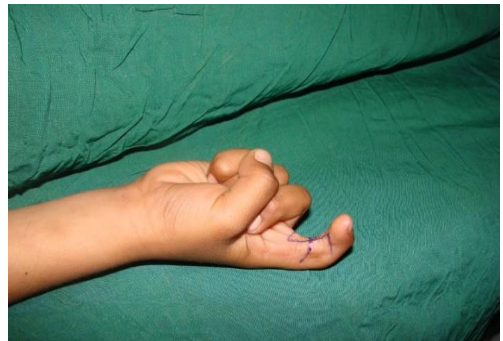

B) Released with four flap Z-plasty.



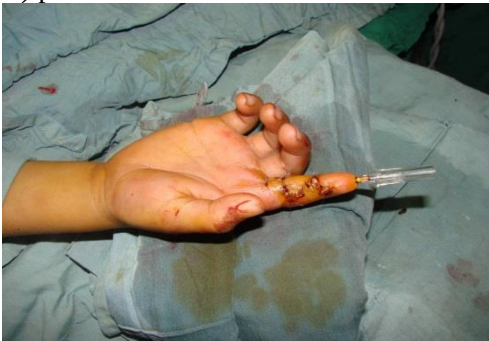

C) Stabilized with wire fixation.

Case (4):



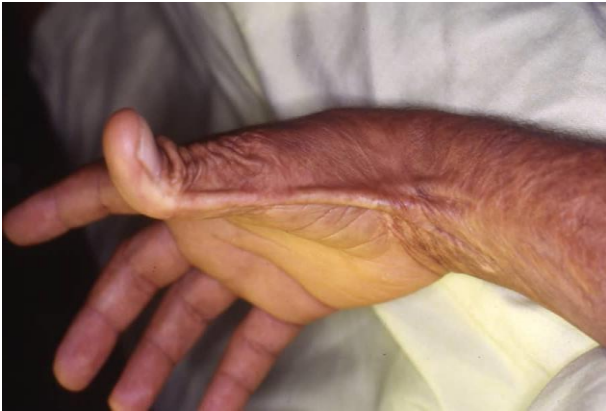

A) post-burn scar contracture for Rt distal arm, wrist and thumb.



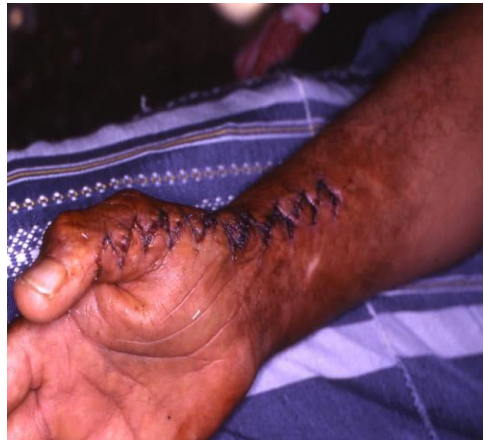

B) managed by release with multiple Z-plasty.

Case (5):



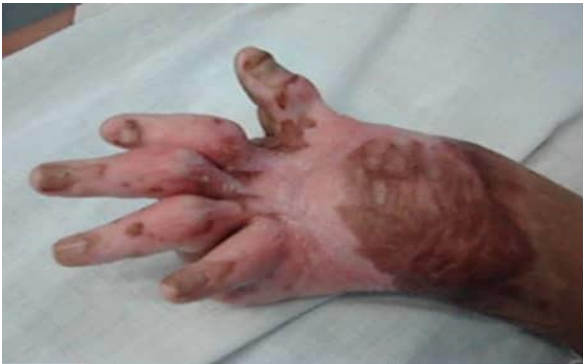

A) post-burn scar contracture of dorsal hand and fingers.



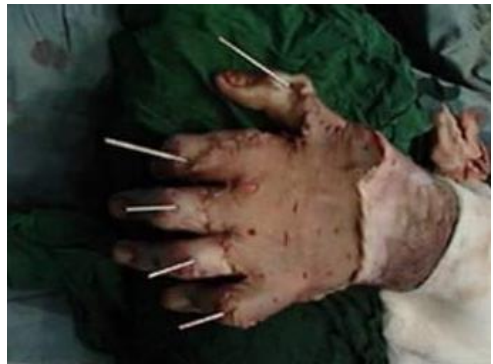

B) After contracture release and coverage by STSG with K-wires fixation.

Case (6):



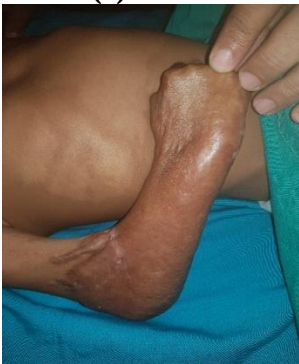

A) post-burn contracted right hand and elbow.



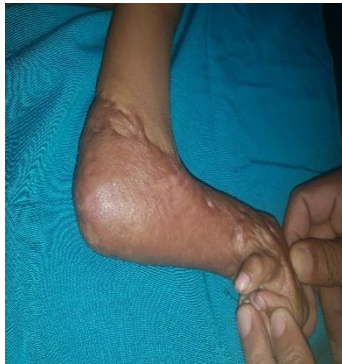

B) post-burn contracted left hand and elbow.



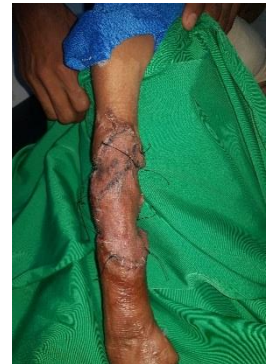

C) Release of right elbow with STSG



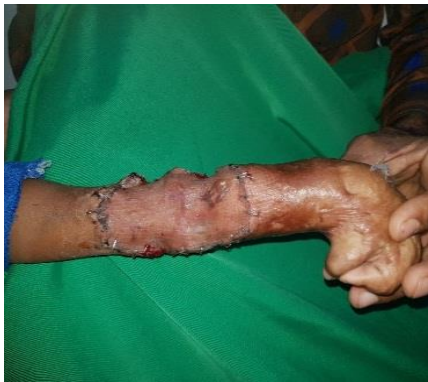

D) Release of left elbow with STSG.



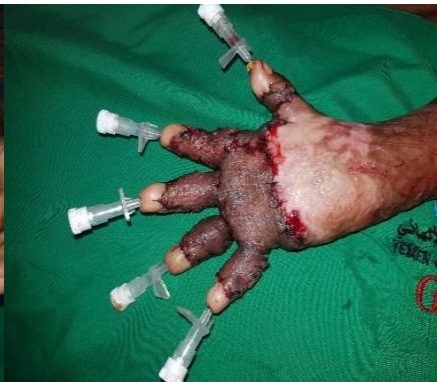

E) Rt hand after release and coverage with STSG and wire fixation.



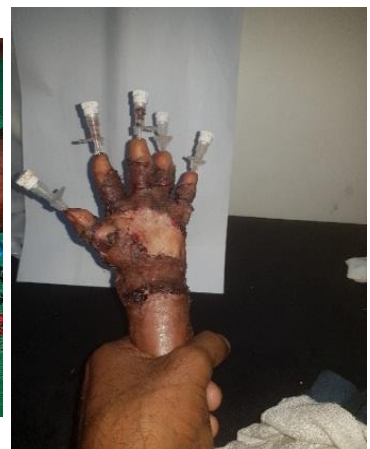

F) Lt hand after release and coverage with STSG and wire fixation.

Case (7):



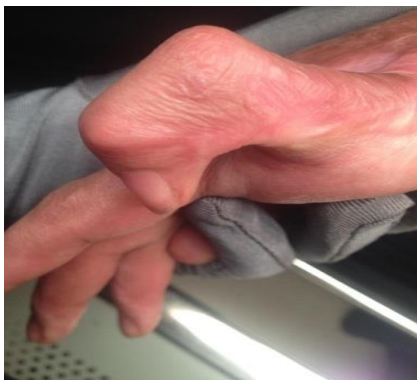

A) Contracture of left little finger volar surface.



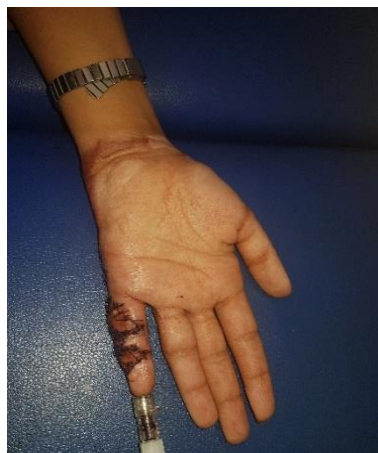

B and C) Contracture release with FTSG coverage and wire fixation.



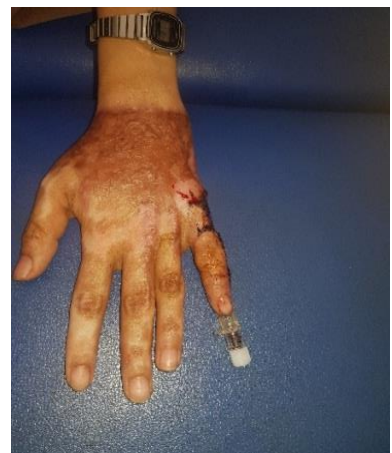

Case (8):



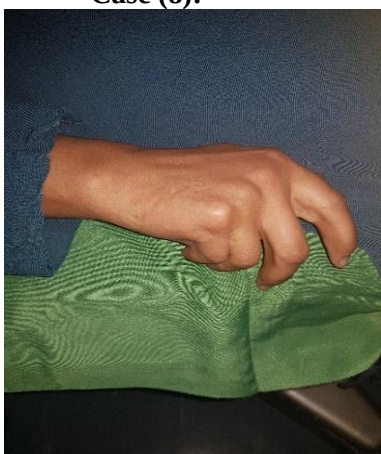

A and B) Rt post-burn contracture of volar surface of index to little fingers.



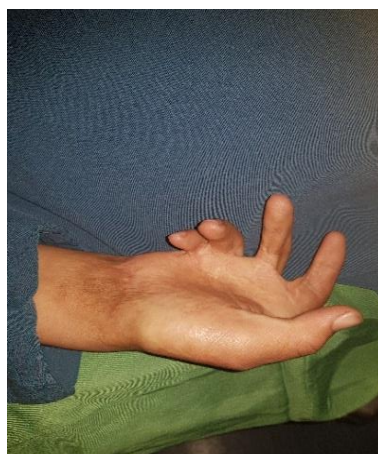

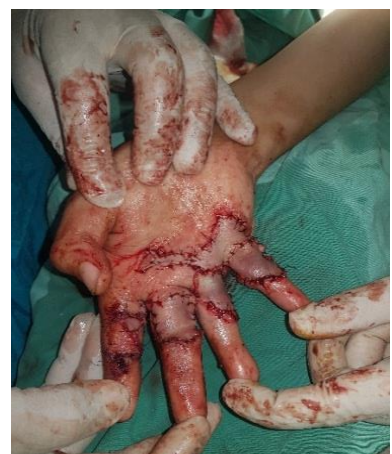

C) release of contractures and coverage by FTSG.

Case (9):



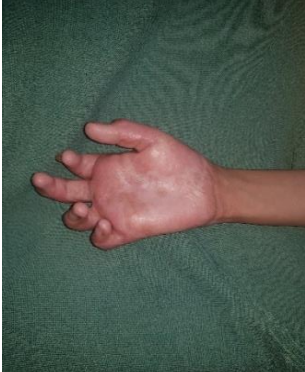

A) Rt post-burn contracture of volar surface of index to little fingers.



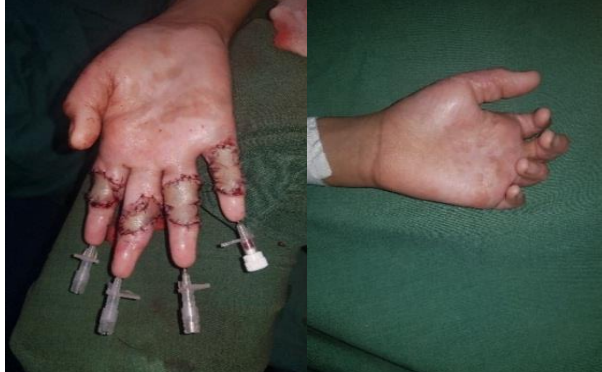

B) release of contractures and coverage by FTSG with wire fixation.



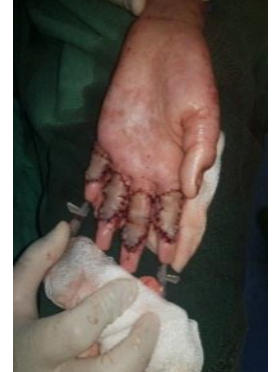

C) Lt post-burn contracture of volar surface of index to little fingers.

D) Release of contractures and coverage by FTSG with wire fixation.

Case (10):



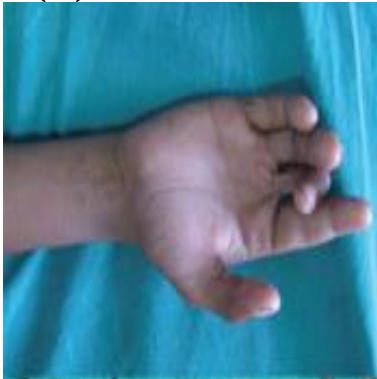

A) Post-electrical burn right middle and ring finger contractures.



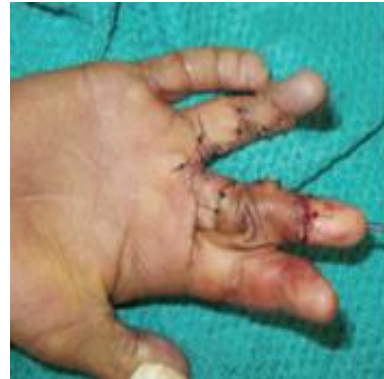

B) Release for ring finger by multiple Z-plasty and middle finger released and resurface by cross finger flap from dorsum of index finger.

Case (11):



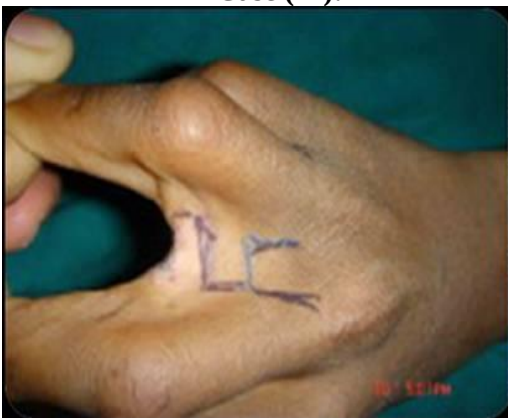

A) Post burn contracture of 2nd to 4th web spaces.



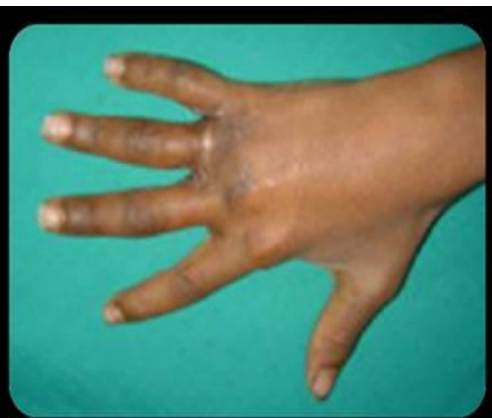

B) Post release of contracture with coverage by square flaps.

Case (12):



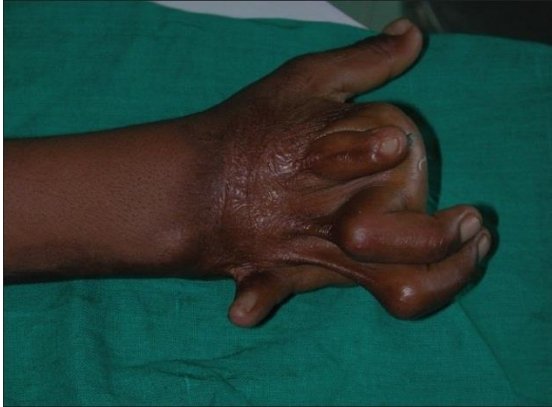

A) Severe Rt dorsal hand contracture.



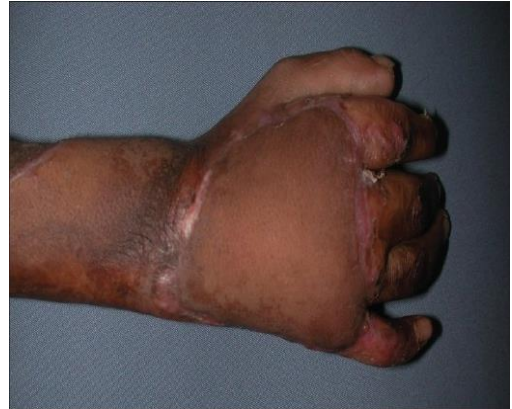

B) contracture release is done and covered with distally based radial forearm flap.

Case (13):



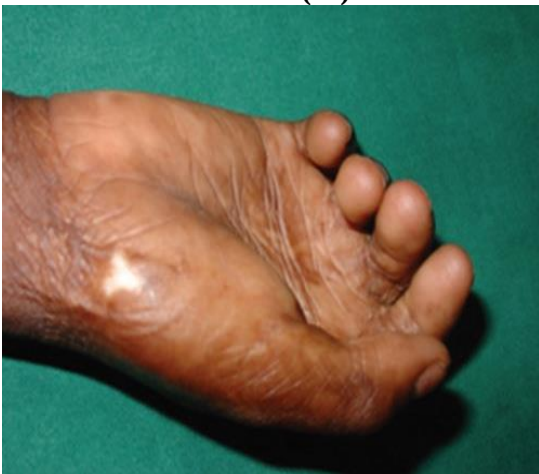

A) Post-burn contracture of volar aspect of Rt index to little fingers.



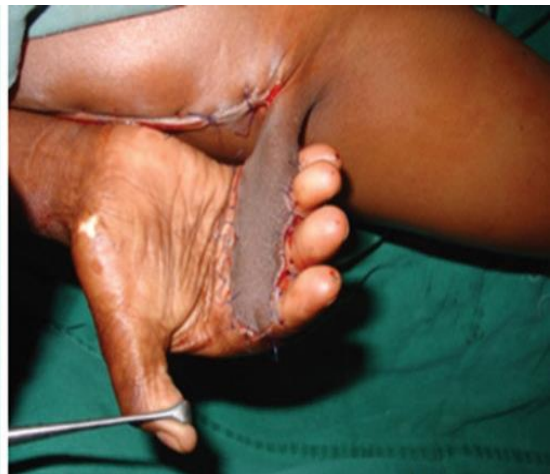

B) Release is done and resurfaced with Groin flap.

Case (14):



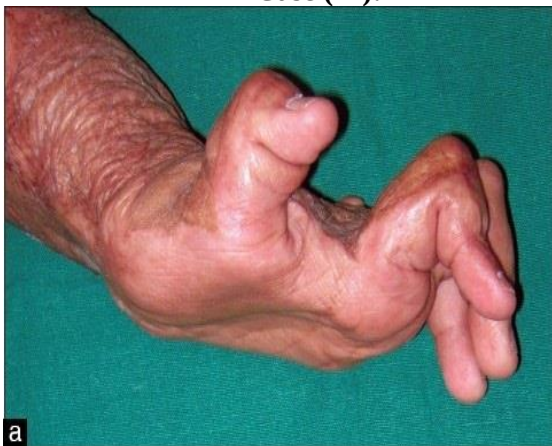

A) Severe dorsal contracture of the Lt hand.



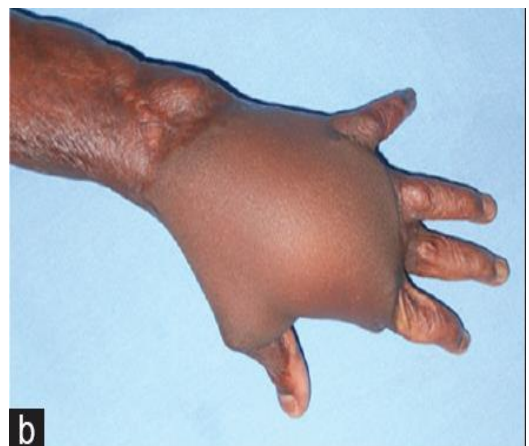

B) After release, the dorsal hand resurfaced with abdominal flap.

Discussion

The hands account for less than 5% of TBSA (2), but loss of the hand constitutes a 57% loss of function for the whole person (8,9). Whether the burned hand is an isolated injury or part of a large total body surface area burn, its loss represents a major functional impairment (10). Treatment of the hands receives high priority because the patient's ability to perform useful work after recovery is to a great degree determined by residual hand function. The functional importance of the hand cannot be overemphasized as much as severe hand burns may leave individuals unable to work or even care for themselves (5).

Post-burn contractures are common and severe in developing countries, like our society. They constitute a significant problem in developed countries as well (3). Hands are involved in more than 80% of all severe burns (11). First degree and superficial second degree burns typically heal satisfactorily within about two weeks and have good functional and aesthetic results. Deep second degree and third degree burns with or without involvement of underlying structures predictably heal by scar tissue formation(2).

As a result at the time of acute management, deep burns can be resurfaced with skin grafts or skin substitutes to hasten wound healing, facilitate early motion and minimizes contracture formation (12). At the time of initial treatment, the hand should be splinted in a functional position. A supervised passive motion protocol should be initiated by a hand therapist as soon as possible after injury and within first two weeks of acute surgical management. At this sub-acute phase, patient should also be fit for pressure garments and silicon sheets. These therapies decrease scar formation through a pressure effect and a state of relative tissue hypoxia (13).

Once functionality limiting contractures have developed, little non-surgical treatment can be offered to reverse the scarring process. As a result, efforts to minimize contracture development are of great importance (2). The classic rule of burn surgery is to delay secondary procedures until scar have fully matured, which takes approximately one year because of the possibility of recurrence (14), whereas other authors advice to operate earlier (15 - 17). Green Height et al have shown that early release is not associated with a worse outcome and argues that, waiting for maturation of the scar is not necessary (18). surgical intervention may be indicated before the scar has fully matured in cases of severe skin contracture with limitation of motion, to prevent secondary tendon and joint contractures. Watson emphasizes that it is important to focus the reconstructive efforts on what the patient desires and requires and not to attempt an over-optimistic goal of normal form and function (19).

Regarding the operative strategy, evaluation of the deformity in each of the components of skin, tendons, joints and bones was done while making the treatment plan. When a hand is severely involved, you must choose procedures that will bring the maximum benefit to the patient at each operative session (20). Kucan and Bash stress that the well described reconstructive ladder should be followed, choosing the simplest

method that will achieve the reconstructive goals (15). In order of increasing complexity, the relevant reconstructive methods are Z-plasty, skin grafts, local flaps, regional flaps, distant flaps, free flaps and cross limb flaps. Good surgical judgment and a sound knowledge of the available flaps are needed to identify and successfully treat those hands that will benefit from flap coverage.

Conclusion

In surgical management of post burn hand deformities, whenever applicable Z plasties and their modification give best functional and aesthetic outcome. Otherwise most of the defects can be covered with skin grafts. Needless to say, strict postoperative regimen of physiotherapy and splinting are a must for optimum outcome. In patient requiring flap, proper selection of flap depending on defect, availability of donor area and surgeon expertise are a prerequisite for optimum outcome.

المُلخَص

د. ناصر القدسي

تُعَدُّ اليد من بين أكثر المواقع شيوعاً للإصابة بشدود وتشوهات ما بعد الحروق، وتمثل مشكلة مشتركة وتحدياً صعباً للعديد من الجراحين الترميميين، و من المهم استعادة الشكل والوظيفة عبر توفير غطاء جلدي عالي الجودة بعد إزالة التشوهات والشدود. هدفنا من هذه الدراسة هو تقييم الإجراءات الجراحية المختلفة لإعادة الترميم بعد إزالة الشدود باليد الناتجة عن الحروق من حيث إعادة الوظيفة والنتائج الجمالية.

تم إعادة إصلاح ٣٠ حالة من حالات شدود اليد الناتجة عن الحروق بين مايو ٢٠١٨م ونوفمبر ٢٠١٩م وفقاً للمكان ونوع الشدود مع التخصيص لكل حالة. تمت متابعة جميع الحالات مع العلاج الطبيعي وأدوات التجبير والنتائج الوظيفية والجمالية لكل إجراء جراحي.

حُلَّت النتائج بحسب الإجراءات الناجحة ونوع الإجراء والمضاعفات والنتائج الوظيفية والجمالية. يمكن إعادة تغطية معظم الحالات بعمل رقع جلدية وقليل من الحالات لديها مؤشر واضح على استخدام سديلة للتغطية والتي يجب التخطيط لها وتنفيذها بحذر.

التغطية بالسدائل المتداخلة ذات التخطيط المناسب تعطي أقصى زيادة في الطول ومن دون مضاعفات مقارنة بالإجراءات الأخرى مع مظهر مقبول. العلاج الطبيعي واستخدام الجبائر بعد العمليات الجراحية ضرورية جداً لكي تعطي نتائج أفضل في جميع الحالات.

References

1. Robson M.C., Smith D.J., Vander Zee A.J. (1992): Making the burned hand functional. *Clinics in Plast. Surg.*, 19:663.
2. Kurtzman LC, Stern PJ (1990): Upper extremity burn contractures. *Hand Clinics*.6:261-79.
3. Nelson D.L. (1997): The importance of the physical examination. *Hand Clinics*, 13:13.
4. Fufa DT, Chuang SS, Yang JY (2014): Post burn contractures of the hand. *Journal of Hand Surgery*. 39 (9):1869-1876.
5. Gkalanl., Zgürl., Gürsu G., Keci A, (1996): Factors affecting results in thermal hand burns. *Annals of Burns and Fire disasters*, 9:222-228.
6. Sabapapathy SR, Bajantri B, Bharathi RR (2010): Management of post burn hand deformities. *Indian journal of Plastic Surgery*, 43 (3):72-79.
7. Mecauley RL (2000): Reconstruction of the pediatric burned hand. *Hand Clin*;16:249-59.
8. American Medical Association (1994): Guides to the evaluation of permanent impairment, 4th ed. Chicago: American Medical Association.
9. Engrav LH, Dutcher KA, Nakamura DY (1992): Rating burn impairment. *Clin plast surg.*19:569-98.
10. Malachy EA, Robert L. Mecauley (2005): Functional and aesthetic reconstruction of burned patient: Boca Raton.
11. Pruitt BAJ, Dowling JA, Moncrief JA (1968): Escharotomy in early burn care. *Arch Surg*, 96:502-07.
12. Stern PJ, Yakuboff KP (2011): Burn contractures In: Chapman MW. Editor. *Chapman's orthopedic surgery*. 3rd ed. Philadelphia, PA:LLPINCOTT Williams and Wilkins.
13. Kregmerman PA, Andres LA, Lucas HD, Silvermann AL, Smith AA (2011): Reconstruction of burned hand. *Plastic Reconstructive Surgery*.127 (2):752-759.
14. Auchauer BM, VanderKam VM (2000): Burn reconstruction. In: Auchauer BM, editor *Plastic Surgery: Indications, Operations, and Outcomes*, Vol 1. St. Louis: Mosby.
15. Kucan JO, Bash D (1992): Reconstruction of the burned foot. *Clin Plast Surg.*; 19: 705-719.
16. Schwarz RJ, Joshi KD (2004): Treatment of post-burn contractures. *J Nephrol Med Assoc.*;43:211-217.
17. Baux S, Mimoun M, Kirsch JM, Zumer L, Berard V (1987): Treatment of elbow contractures in burns. *Burns Int Therm Inj.*;13:241-244.
18. Greenhalgh DG, Gaboury T, Warden GD (1993): The early release of axillary contractures in pediatric patients with burns. *J Burn Care Rehabil*;14:39-42.
19. Watson S (2001): Hand burns. *Repair Reconstr.* 2:2-4.
20. Salisbury RE (2000): Reconstruction of the burned hand. *Clin Plast Surg.* 27:65-69.